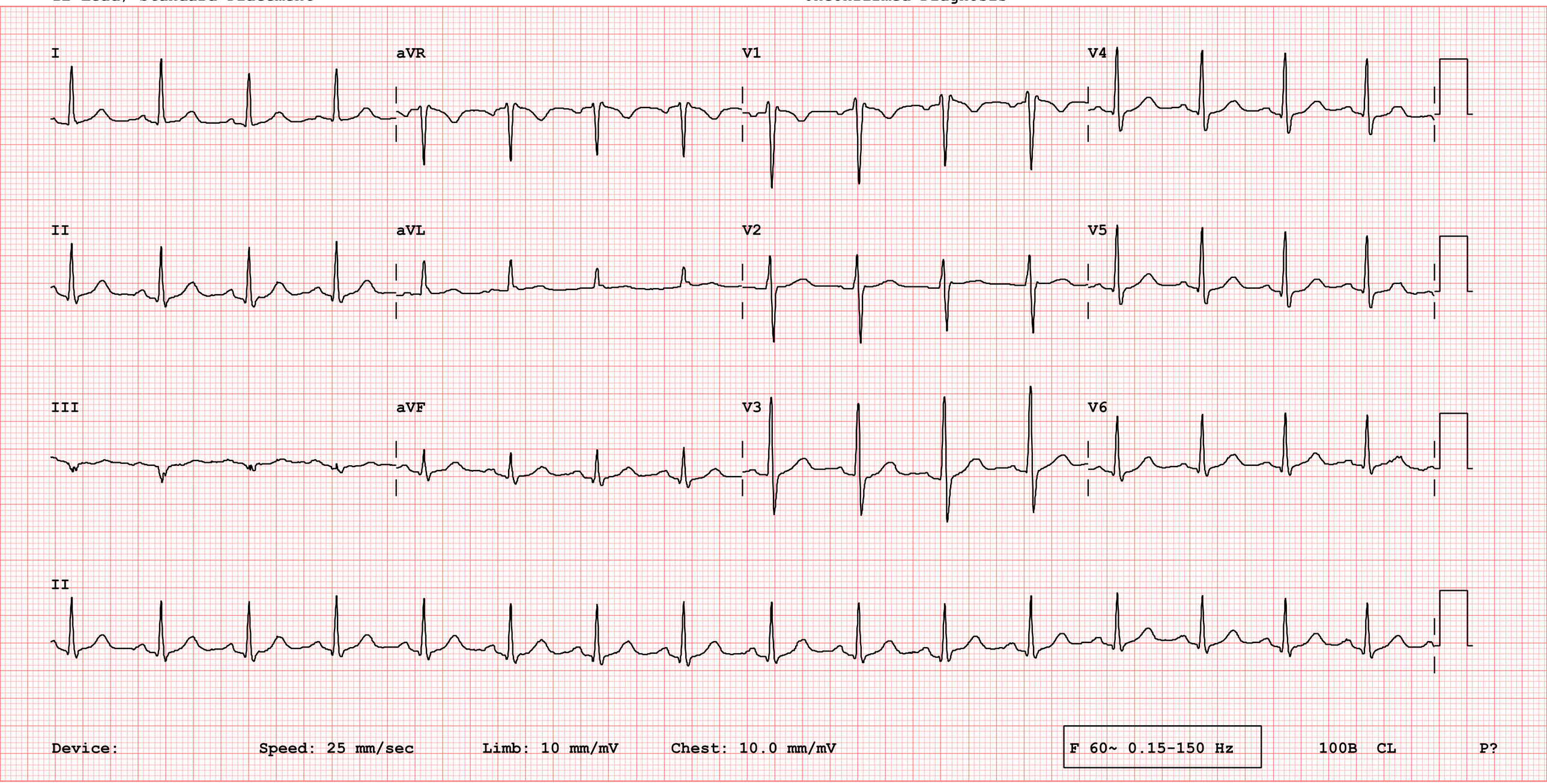
CHIRRA THIRUPATHI 29/09/2020 12:49:35

44 Years Male SRINIVASA HEART CENTRE,HNK,WGL.

Rate	96	. SINUS RHYTHM	normal P axis, V-rate 50- 99
RR	625	. PROBABLE LEFT ATRIAL ENLARGEMENT	P >50mS, <-0.10mV V1
PR	154	. RSR' IN V1 OR V2, PROBABLY NORMAL VARIANT	small R' only
QRSD	101		
QT	352		
QTcB	445		
QTcF	412		
--AXIS--			
P	55		
QRS	13		
T	41		

- BORDERLINE ECG -

12 Lead; Standard Placement Unconfirmed Diagnosis



Device: Speed: 25 mm/sec Limb: 10 mm/mV Chest: 10.0 mm/mV F 60~ 0.15-150 Hz 100B CL P?